



CARDIORISK AAA SCREENING

Patient Name: HAIGHT, DIANE Date: 12-08-2023

DOB: 12/10/1945 Sex: F

Referring Provider: SCOTT BELL

Vascular Technician: MICHELE WALTERS

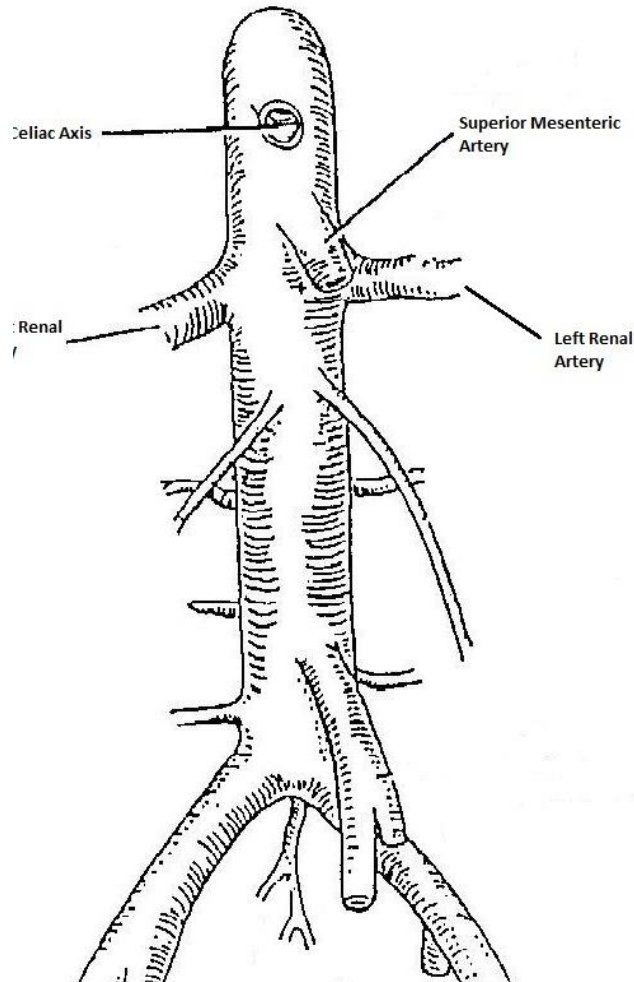

Aorta Prox

1.7 cm Trans X 1.7 cm AP

Aorta Mid

1.8 cm Trans X 1.7 cm AP

Aorta Distal

1.4 cm Trans X 1.4 cm AP

Comments: No Abdominal Aortic Dilatation / Aneurysm was identified in the submitted images. There was no plaque identified in the submitted images.



